# Male Reproductive System

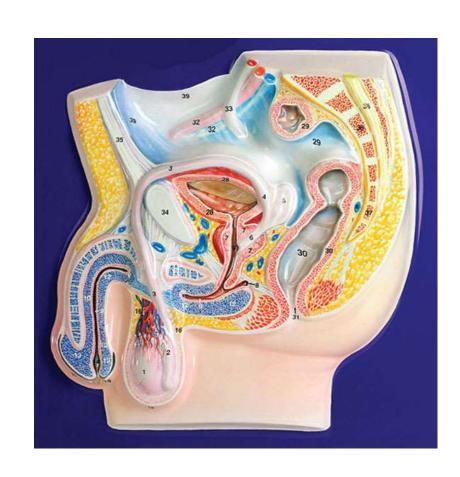

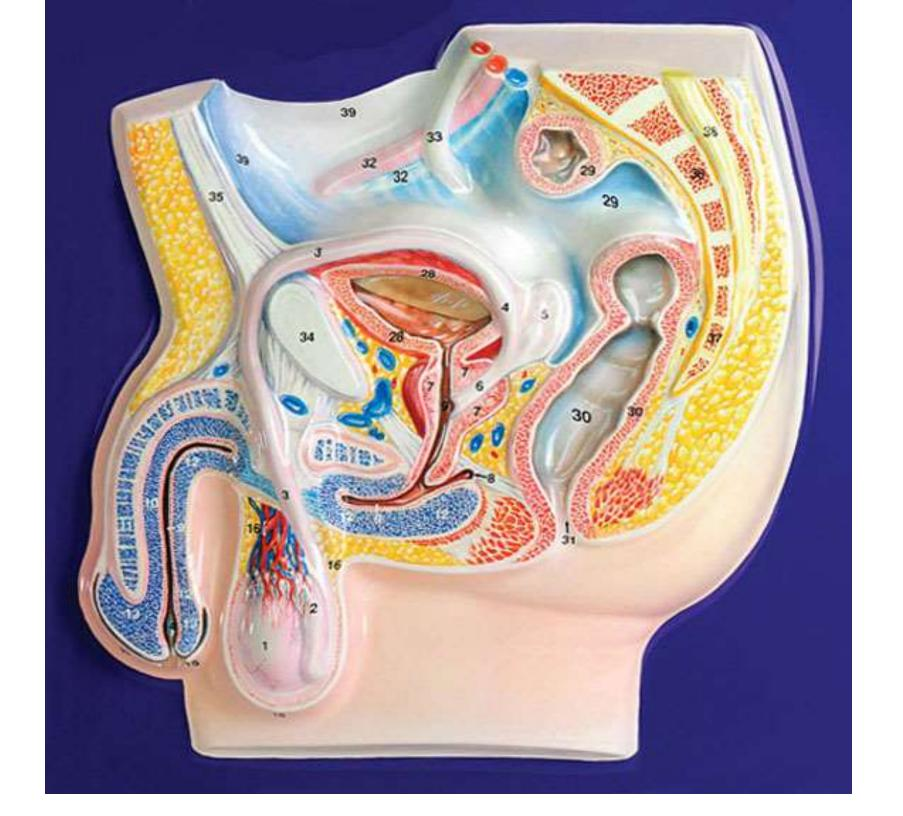

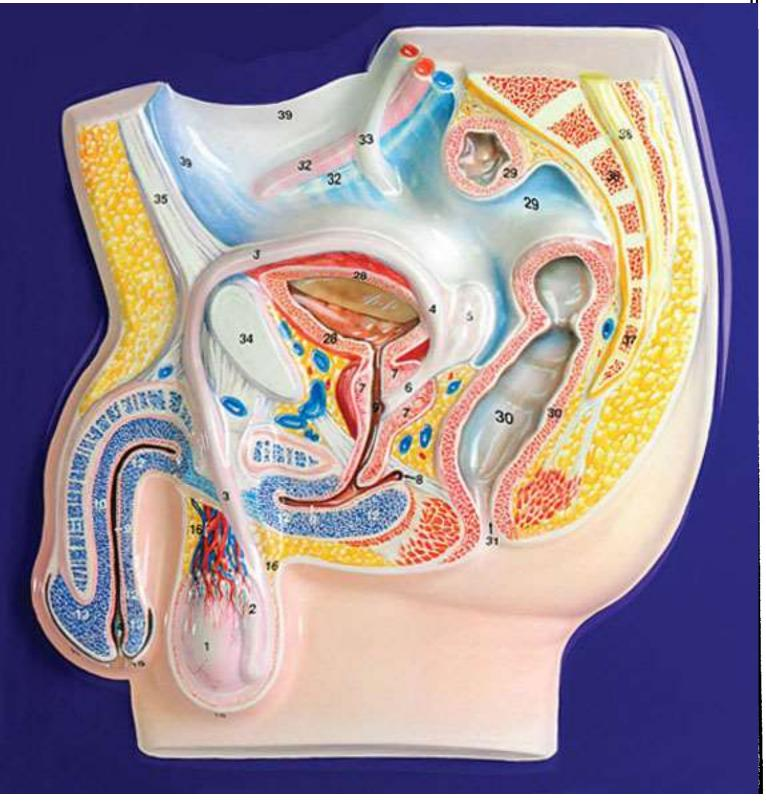

### KEY

## Organs and structures primarily associated with reproduction

- 1. Testis (one of two in body)
- 2. Epididymis (one of two in body)
- 3. Ductus deferens (one of two in body)
- 4. Ampulla of ductus deferens
- 5. Seminal vesicle (one of two in body)
- 6. Ejaculatory duct
- 7. Prostate gland
- 8. Bulbourethral gland (one of two in body)
- 9. Urethra
- 10. Penis
- 11. Corpus cavernosum of penis
- 12. Corpus spongiosum of urethra
- 13. Glans of penis
- 14. Fossa navicularis of urethra
- 15. Prepuce or foreskin of penis
- 16. Scrotum

#### The spermatozoon

- 17. Head of sperm
- 18. Nucleus
- 19. Vacuole
- 20. Anterior head cap
- 21. Posterior head cap
- 22. Surface membrane
- 23. Neck
- 24. Body or middle piece
- 25. Axial filament
- 26. Mitochondria
- 27. Tail

### Other pelvic organs and structures

- 28. Urinary bladder
- 29. Colon (sigmoid)
- 30. Rectum
- 31. Anus
- 32. External iliac artery and vein
- 33. Hypogastric artery
- 34. Pubic symphysis
- 35. Linea alba (ligament/fascia between rectus abdominalis muscle)
- 36. Sacrum (vertebral bones)
- 37. Coccyx bone
- 38. Cauda equina (sacral nerve bundle)
- 39. Peritoneal cavity