The Digestive System #1

Wall Chart











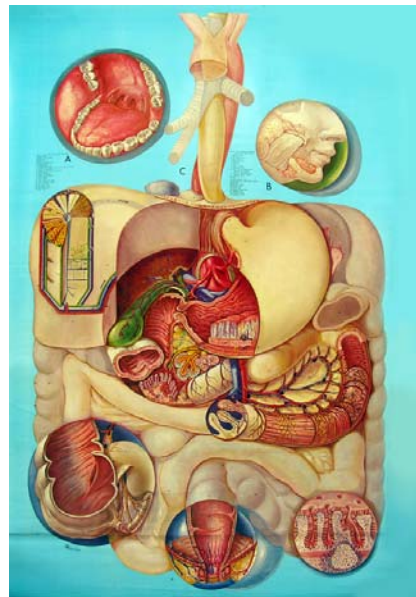

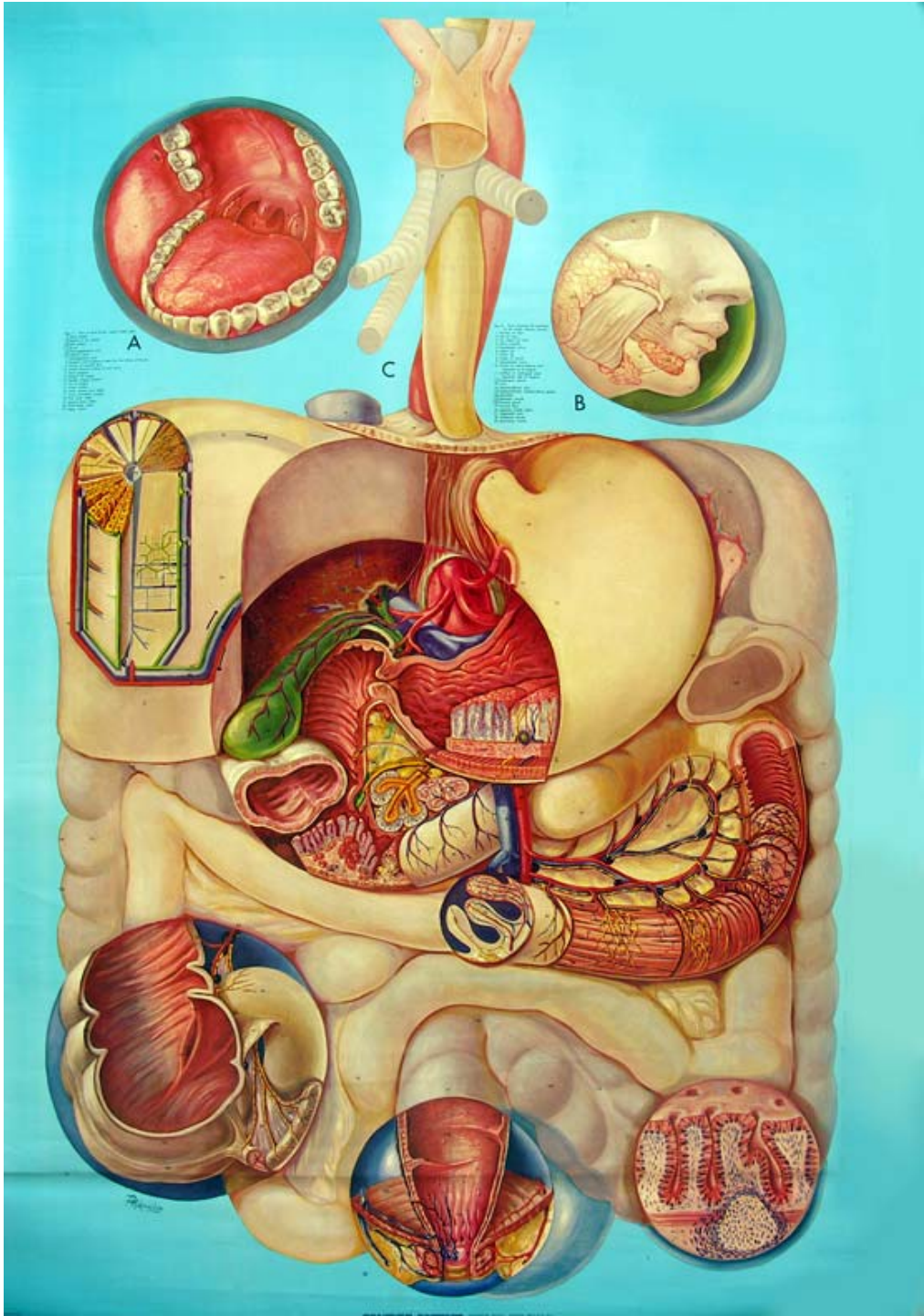

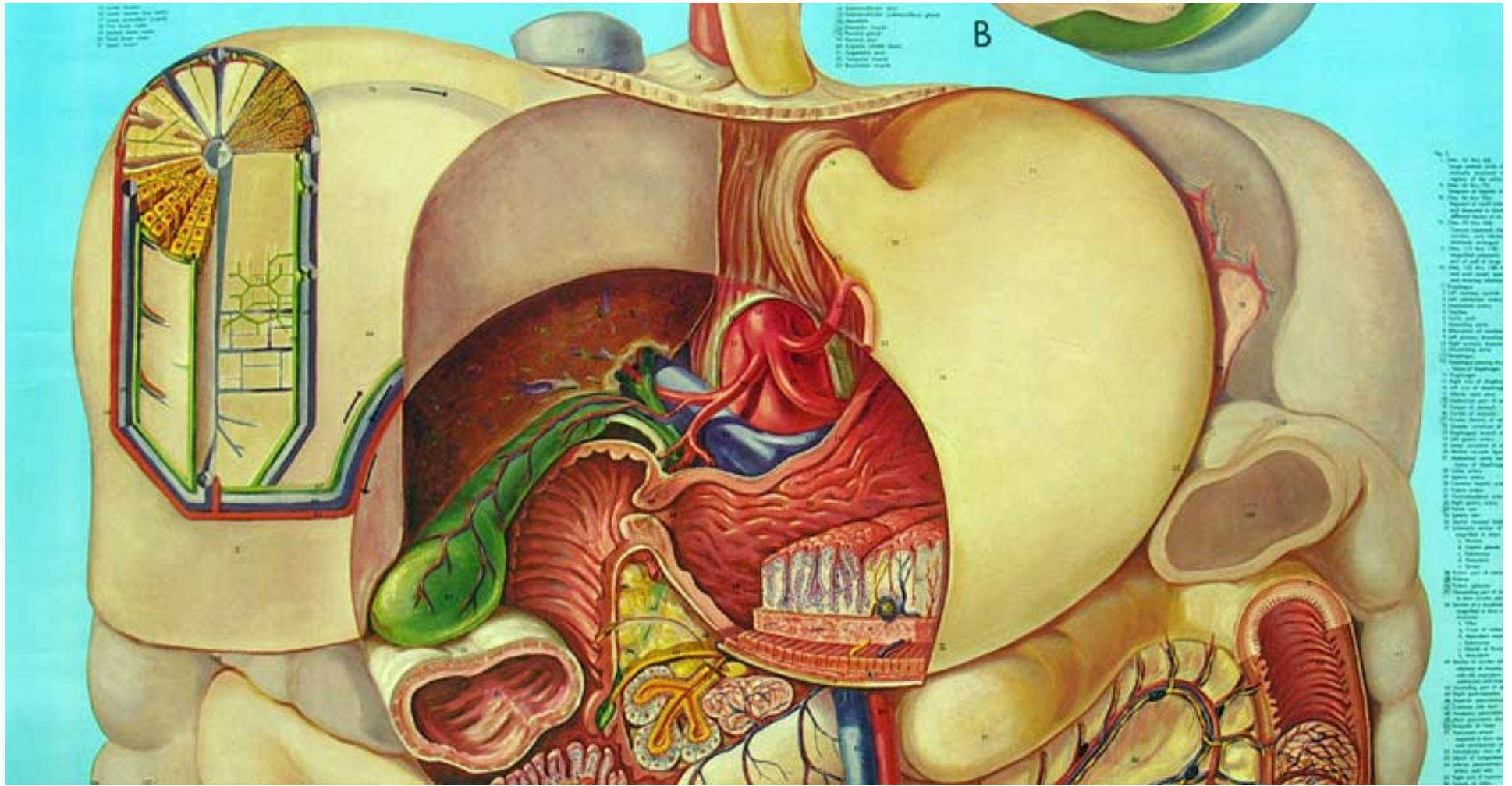

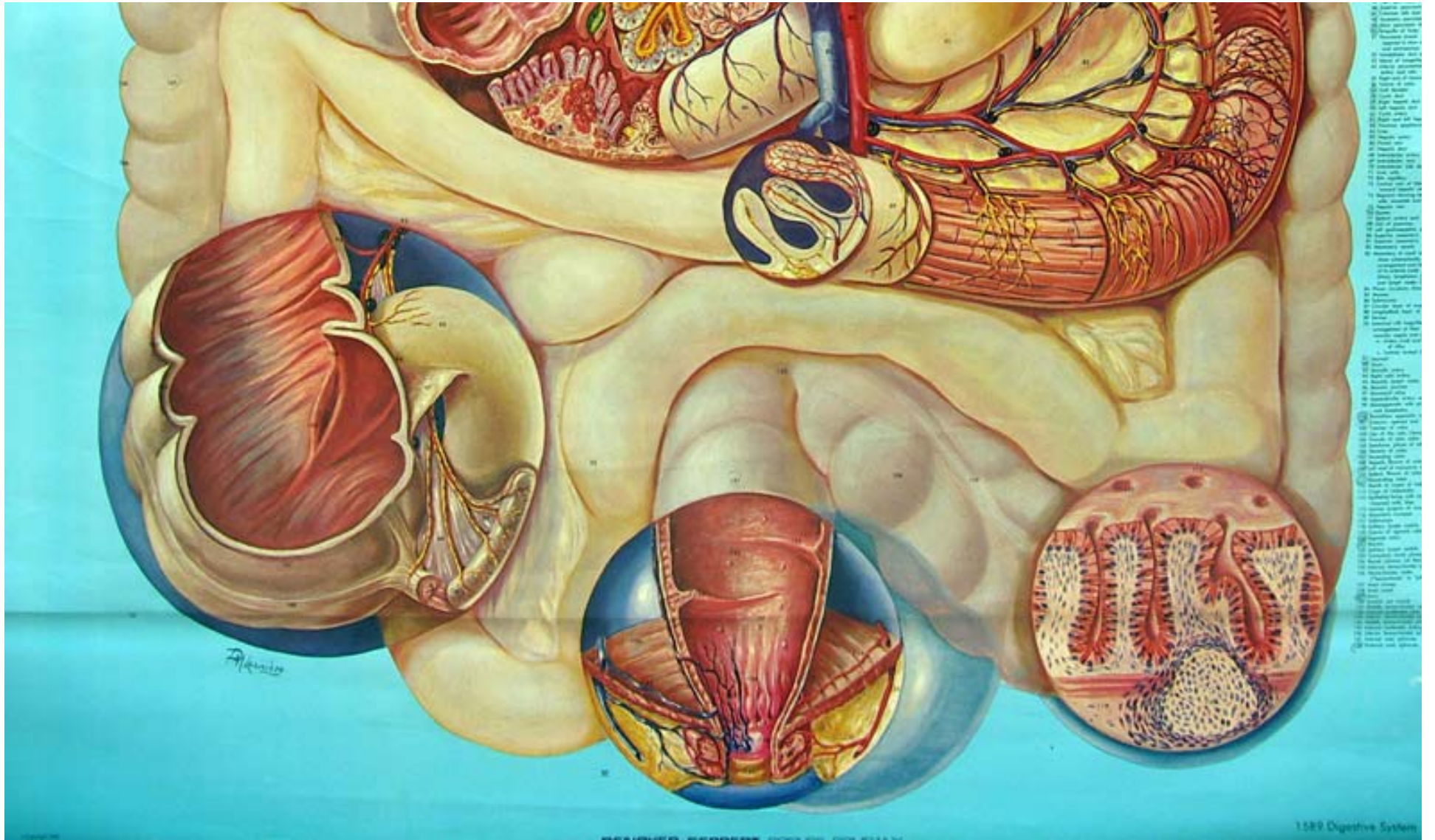

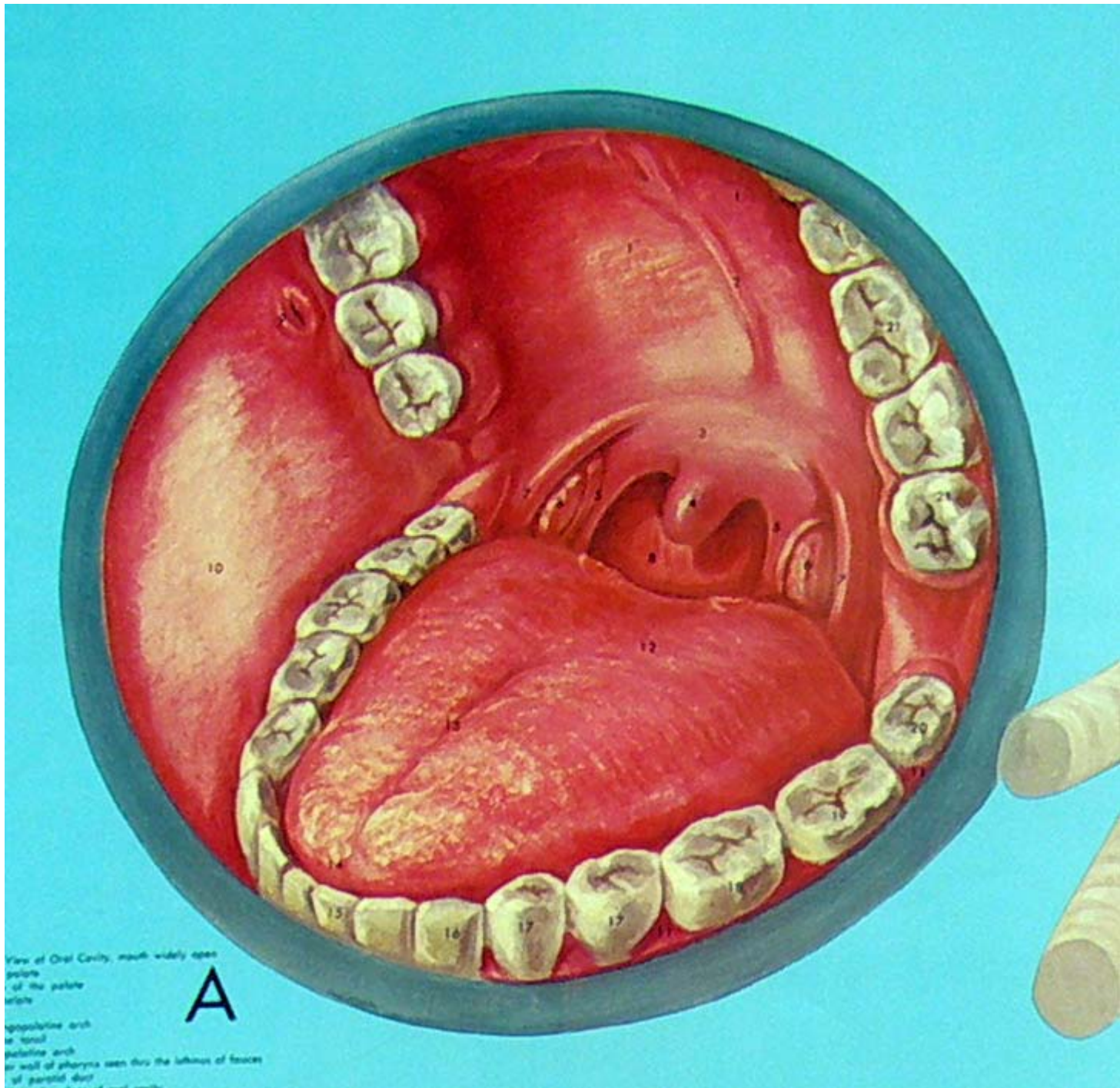

View of Oral Cavity, mouth widely open
 anterior
 of the palate
 arch
 epiglottic arch
 or tongue
 palatine arch
 or wall of pharynx seen thru the larynx of fauces
 of parotid duct

